CARING FOR PATIENTS WHO ARE INDIGENOUS IN NORTH DAKOTA

Dr. Sarah Cavanaugh

DR. CAVANAUGH







TRIBES IN ND

- Spirit Lake Nation
- Standing Rock Sioux Tribe
- Three Affiliated Tribes
 - Mandan, Hidatsa, and Arikara
- Turtle Mountain Band of Chippewa
- Sisseton- Wahpeton Oyate Nation

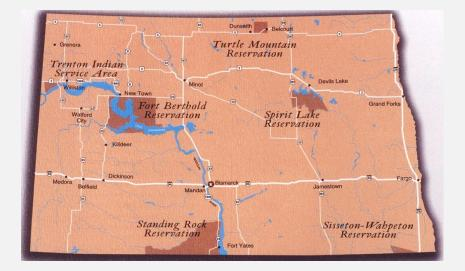

HISTORY

- Native Americans have legal rights to federal health care services.
 - Snyder Act of 1921 & Indian Health Care Improvement Act (IHCIA) of 1976
- IHS operate within the U.S. Dept of Health and Human Services
- Serving approximately 2.2 million
- Three major branches
 - Federally operated direct health care services
 - Tribally operated health care services
 - Urban Native American health care services and resource centers
- Increasing trend to tribal self governance

TRIBAL SELF-GOVERNANCE

- Option to:
 - receive direct services from IHS (traditional IHS system)
 - Assume responsibility for healthcare with option to contract with IHS
 - Fund establishment of their own programs or supplementation of ISDEAA programs
- More than half of the IHS appropriation is currently administered by tribes through self-determination contracts of self-governance compacts

GENERAL FINDINGS

- High rates of extensive decay
- Similar rates of periodontal disease to general population
- High rates of early childhood caries
 - Many hospital cases
- Consistent removable pros
 - Dentures and partials

TRIBAL CLINIC VS. IHS FACILITY

- Ability to offer more services
 - Example: Removable pros
- Ability to have upgraded equipment
 - CEREC/ nitrous

CASE STUDY I

PATIENT: K.J.

- 58 year old female
- Medical History significant for:
 - Arthritis
 - Tobacco Use
 - 1/2 pack- I pack a day
- Allergies:
 - Codeine
 - Penicillin
- Medications
 - Tramadol 50 mg tab daily
 - Cyclobenzaprine 10 mg Tab daily

FIRST APPOINTMENT

- Presented to clinic as emergency, walk-in patient
- CC: "The front of my bridge moves around and this tooth hurts (patient pointed to tooth #10."
- Assessment:
- Tooth #6: pulp necrosis, normal apical tissue, recurrent caries, non restorable.
- Tooth #9: normal apical tissue, recurrent caries
- Tooth #10: symptomatic apical periodontitis, symptomatic irreversible pulpitis

PERIAPICAL RADIOGRAPHS

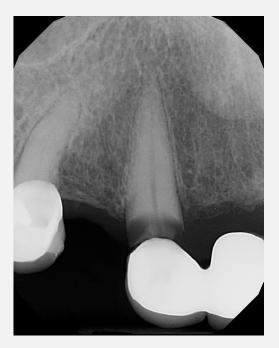

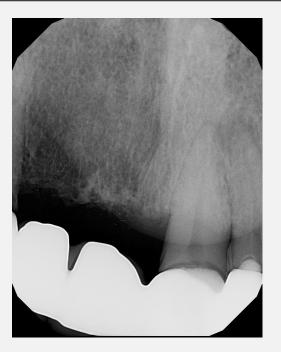

HYGIENE APPOINTMENT

- CC:"(#4) hurts"
- Patient has severe gag reflex- difficult time with cleaning
- Patient previously had a flipper that she could not wear
- Implants are not an option due to finances
- #2- Buccal class V
- #4- Lingual class V- Referred pain from #29
- #9 and #10- have decay ML/DL on margin
- #29- buccal fistula

PANO

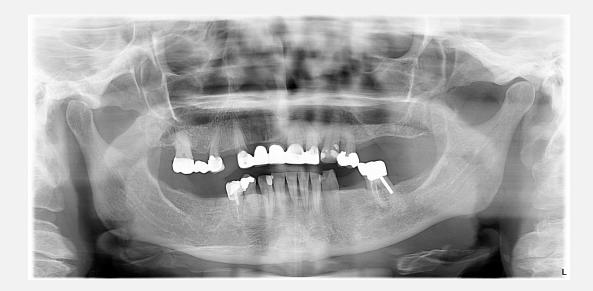

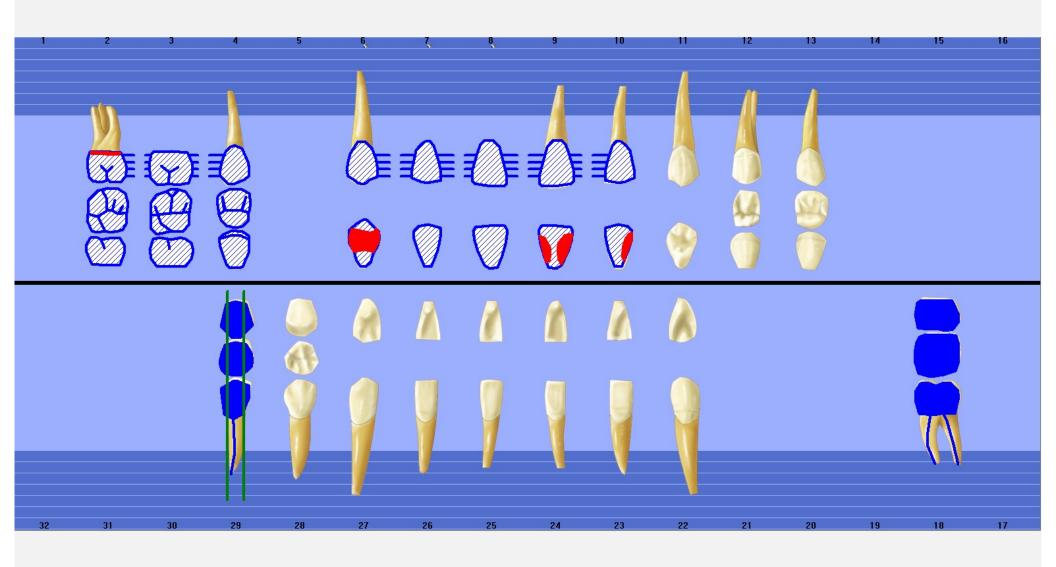

REVIEW

APPOINTMENT I

- #6 EXT
- #10 RCT/ EXT

APPOINTMENT 2

- #6 EXT
 - Patient will be edentulous from #5- #8
- EXT #29
- Patient cannot tolerate removable pros

TREATMENT OPTIONS (CLASS PARTICIPATION HIGHLY ENCOURAGED)

- Do nothing
 - Active infection
- EXT #6 and remove bridge, RCT #10, crown #9 and #10
 - Patient will be partially edentulous Mx anterior

CASE STUDY 2

PATIENT A.C.

- 4 year old male
- No significant findings in medical history
- Presented to clinic as emergency, walk-in with grandma

RIGHT FACIAL SWELLING

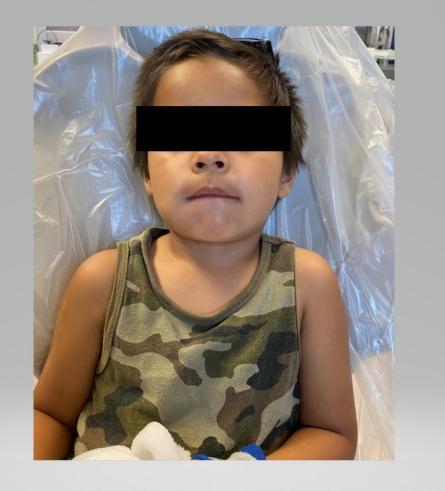

MAXILLARY

#A: O #B: DO #C: No caries #D-G: MIDLF #H: F5 #I: OL #J-O

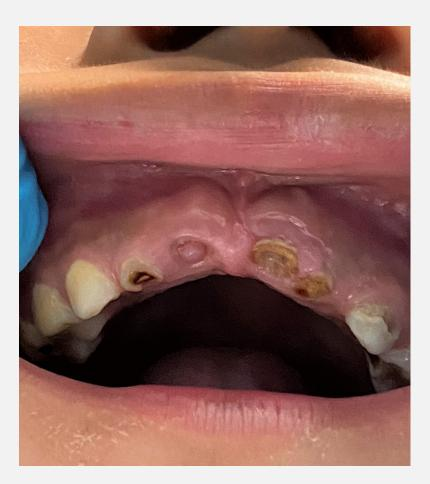

MANDIBULAR

#K- DOLB #L: DO #S: DOLB #T- O

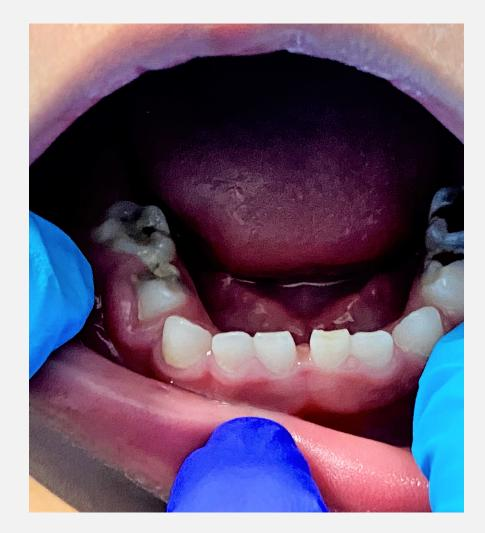

TREATMENT

- What I did:
 - Due to clinic limitations
 - Prescribed antibiotics and referral to pediatric clinic

 Discuss other treatment options available for clinics with limited pediatric experience/ equipment

FAMILY STRUCTURE

- Drugs and alcohol
- Extended family
- Social Services

QUESTIONS & DISCUSSION

PIDAMAYA! THANK YOU!